

ФИО: \_\_\_\_\_

Пол: **Женский**

Возраст: 77

Вес: 78

Рост: 165

Дата: 2021-10-18

Время: 11:14:40 UTC+3

ЧСС: 78/мин

ЧСС мин.: 10/мин

ЧСС макс.: 118/мин

Ритм: **Синусовый**

ЖЭС: 0

НЖЭС: 76

Фильтр: 50 Гц; 0.5-35 Гц; ЦФВЧ, 25 мм/с 10 мм/мВ

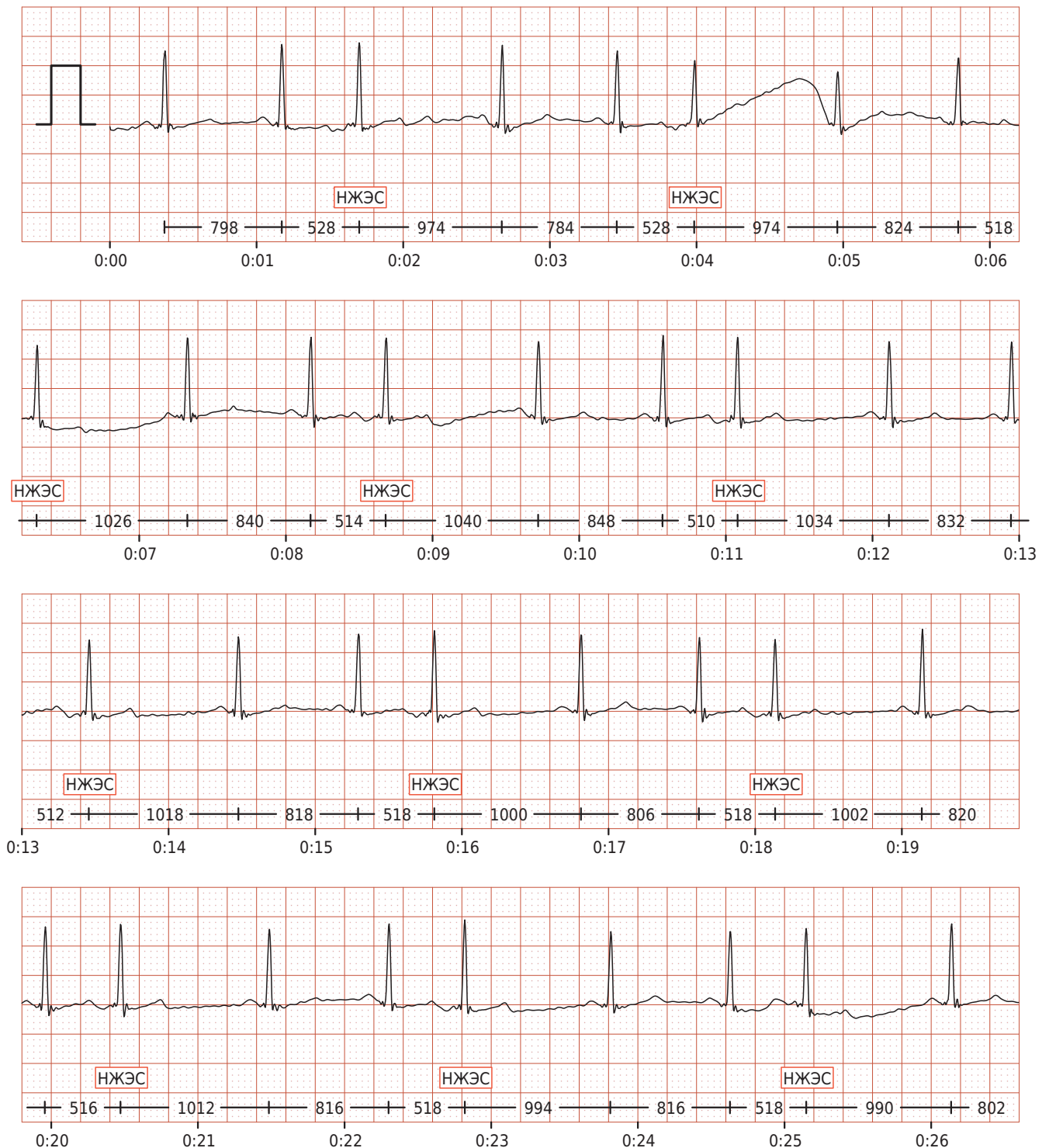

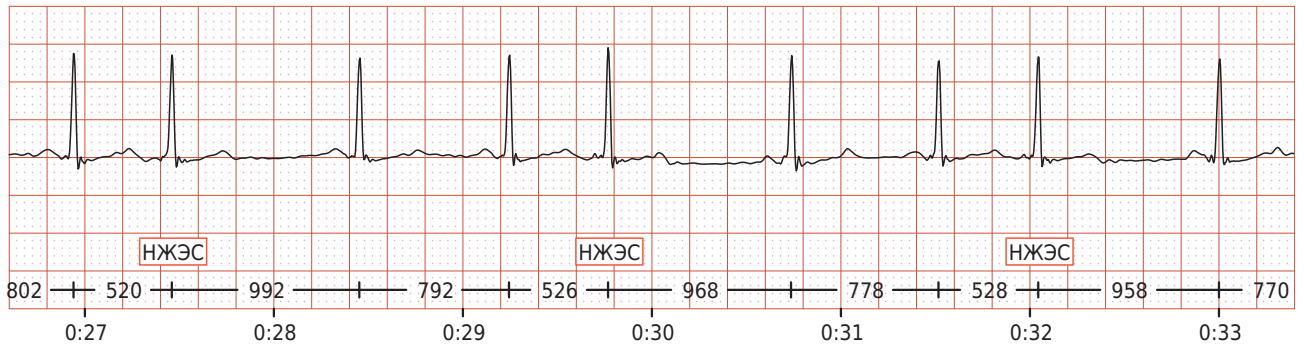

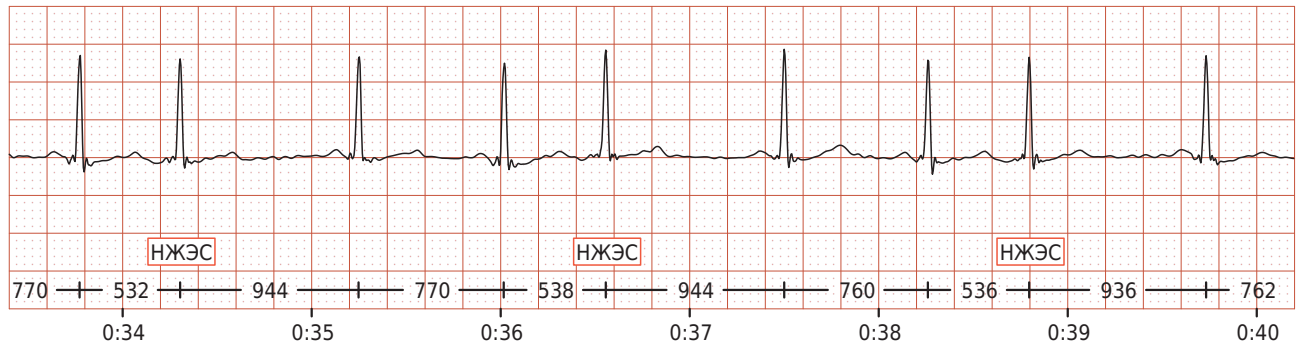

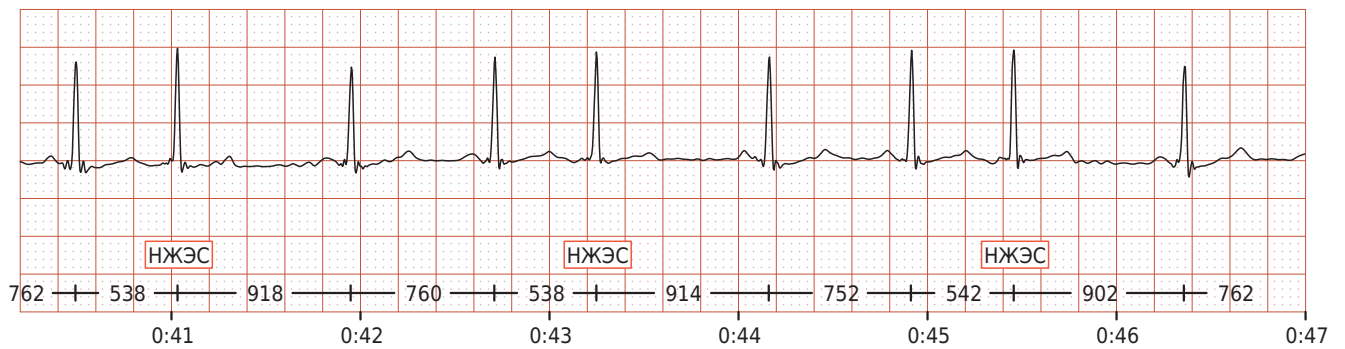

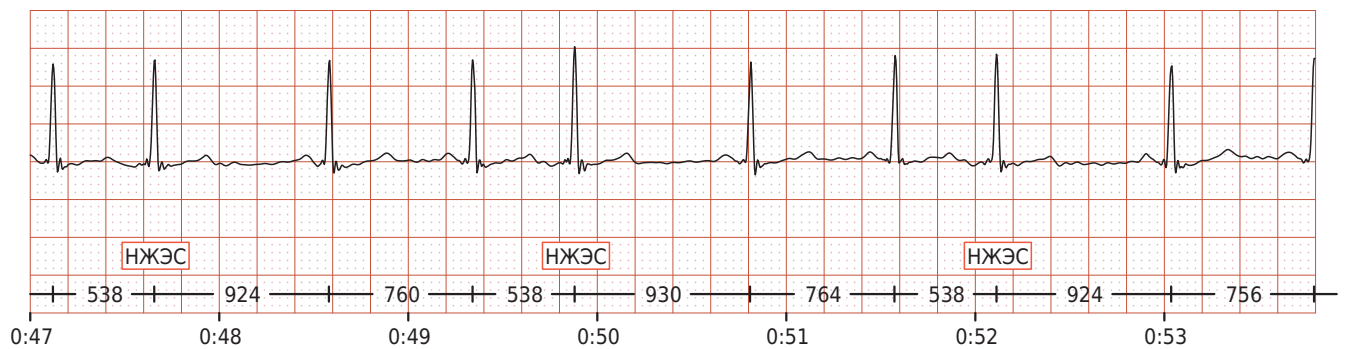

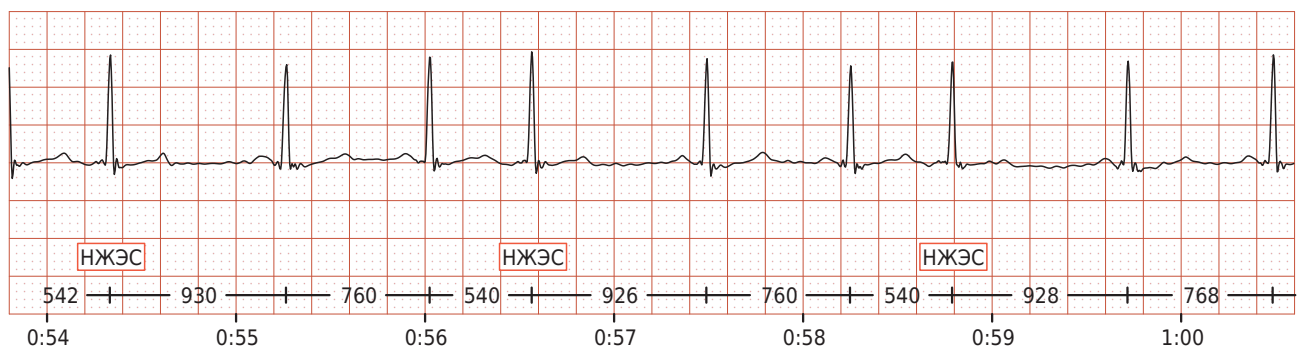

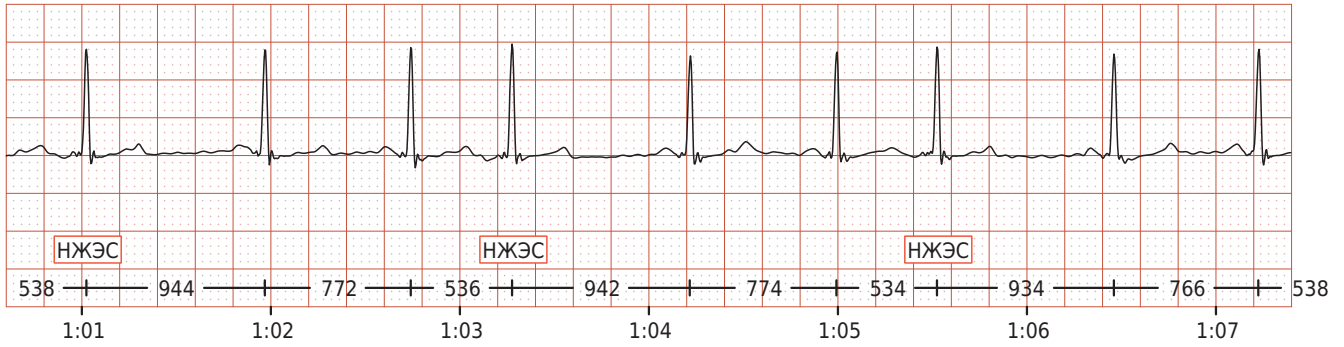

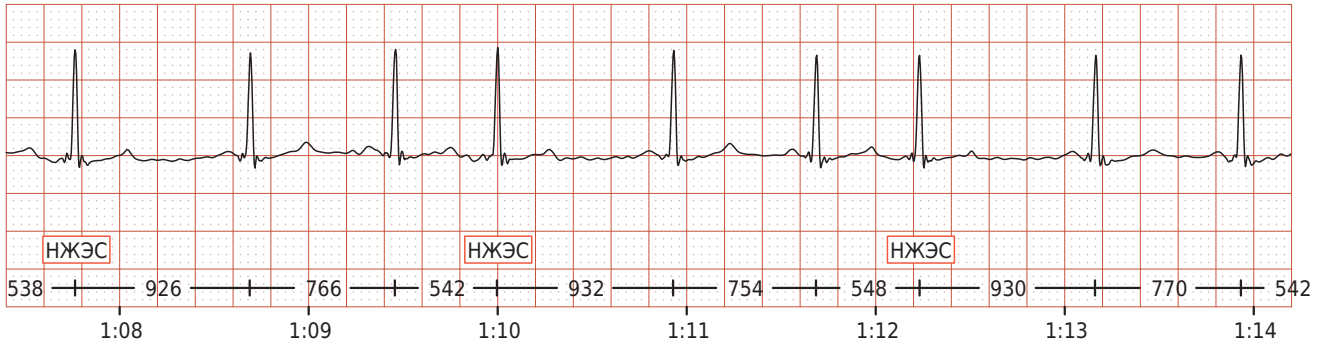

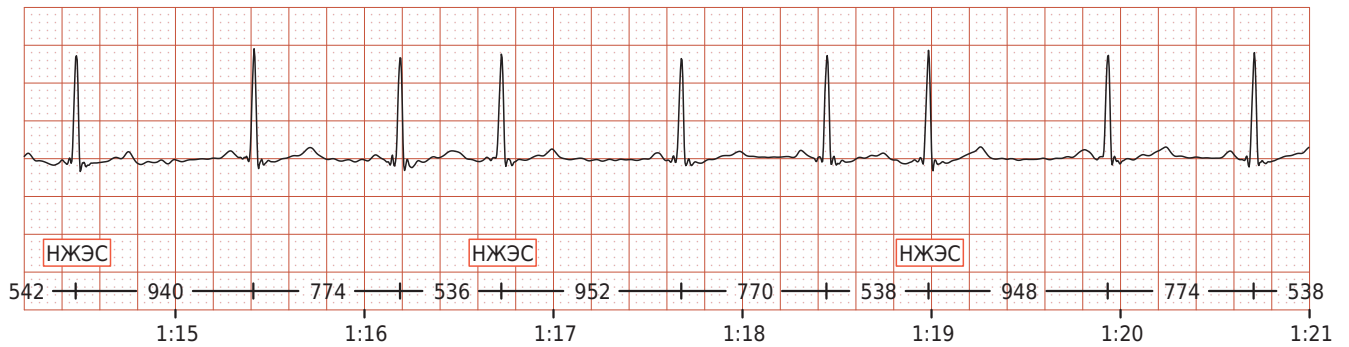

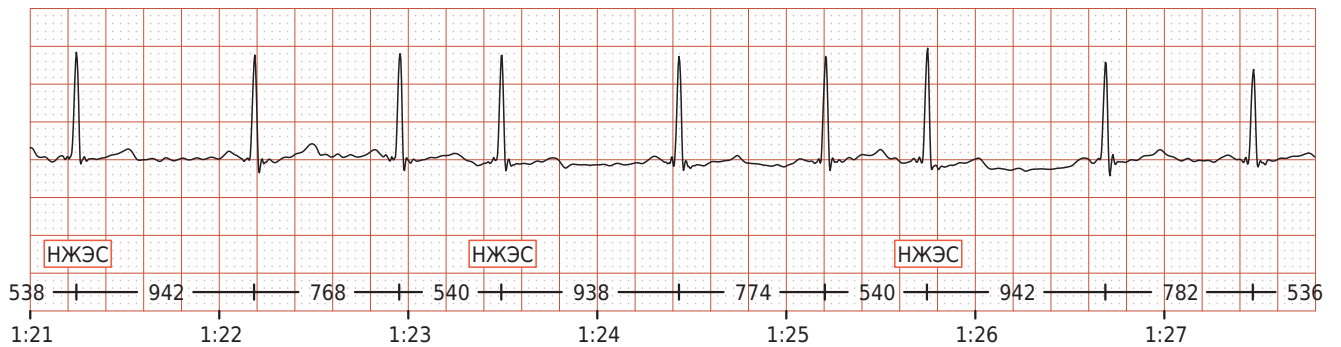

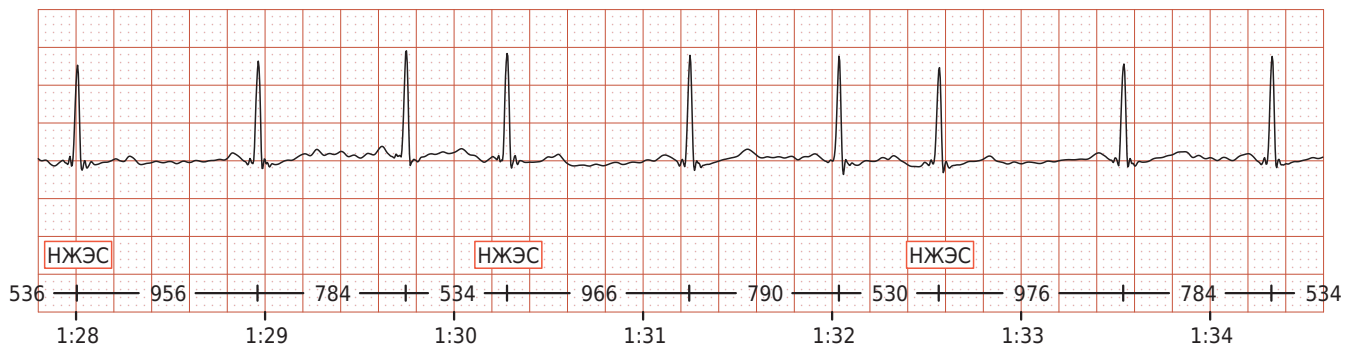

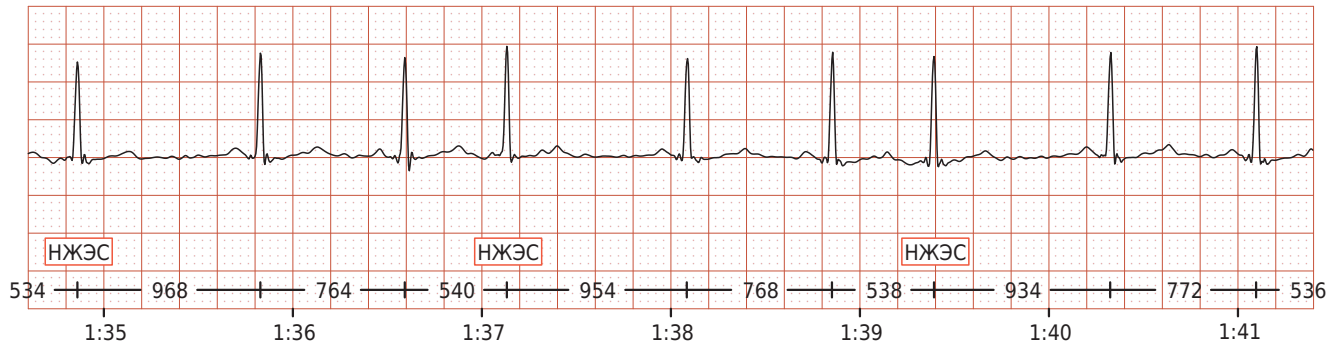

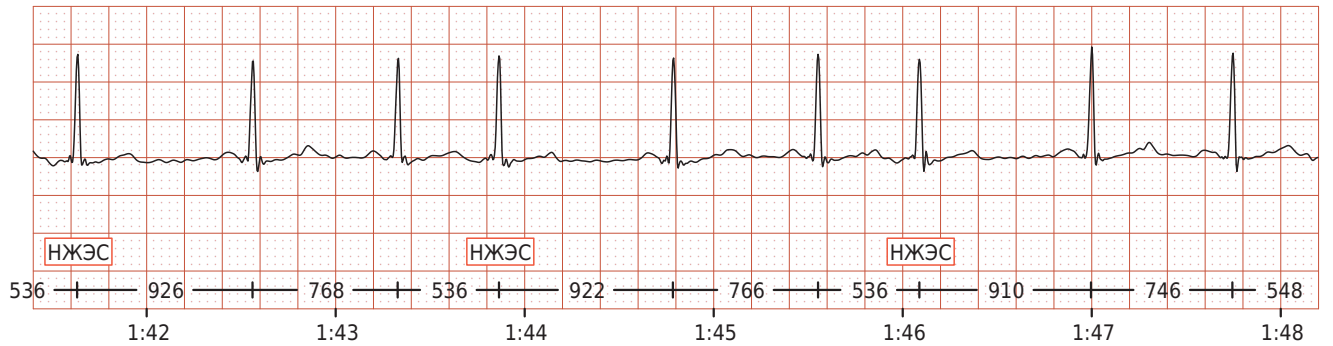

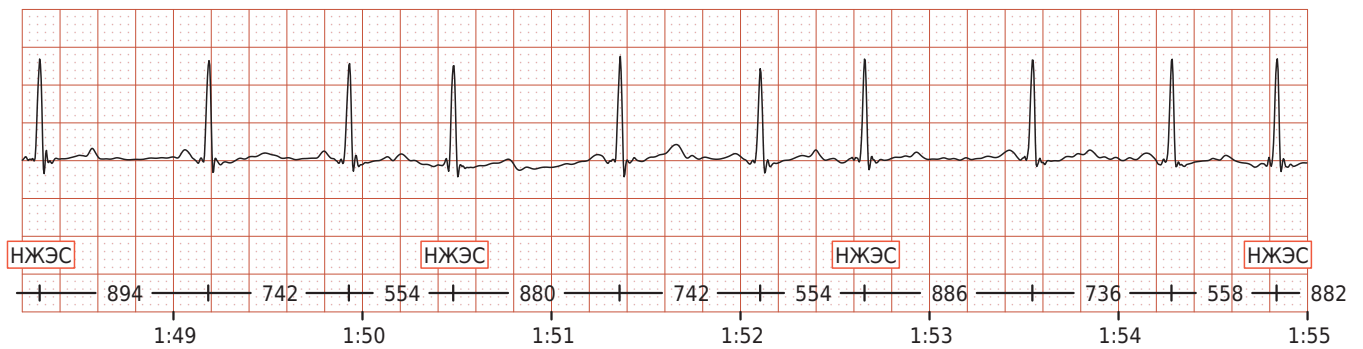

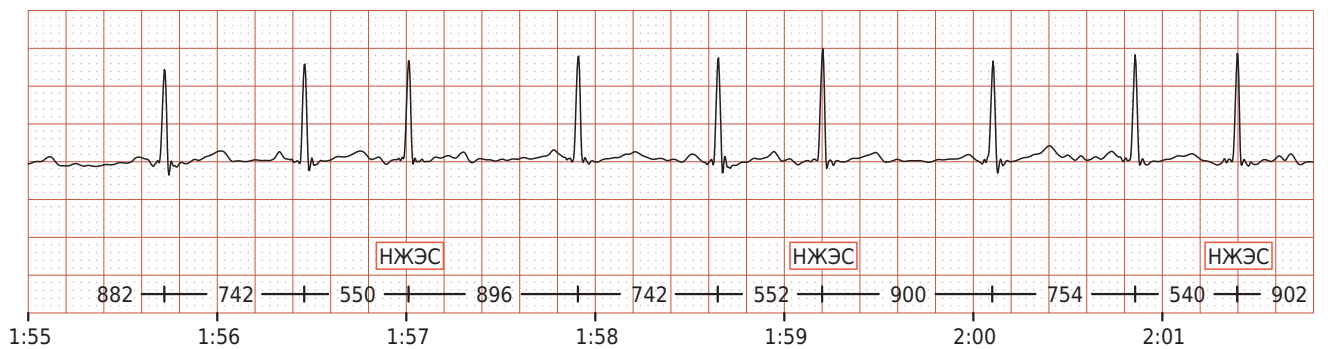

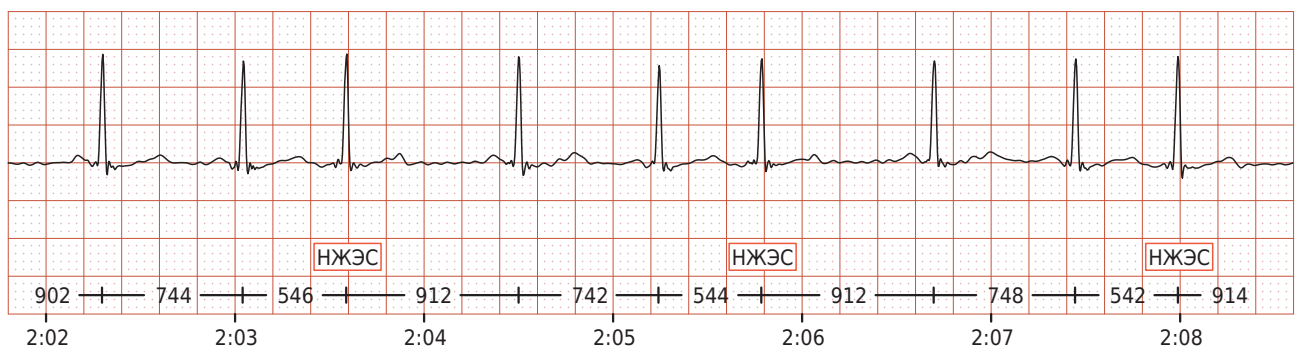

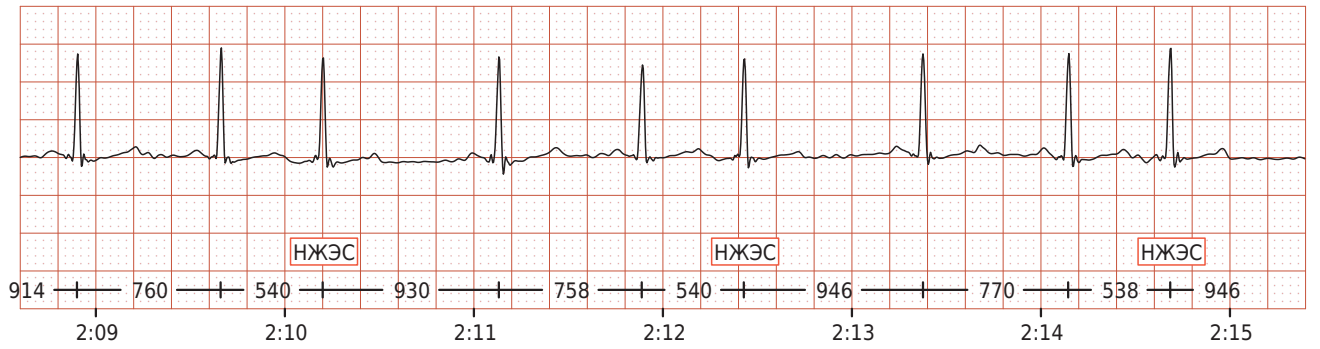

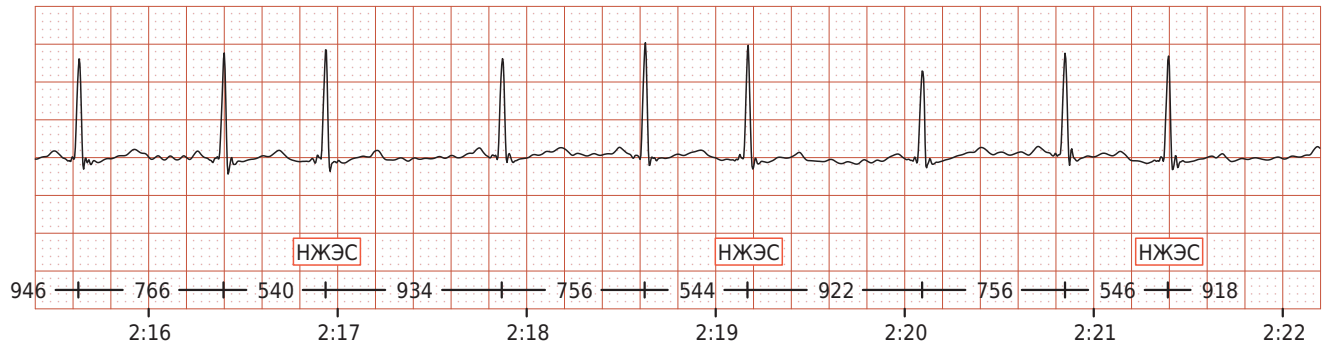

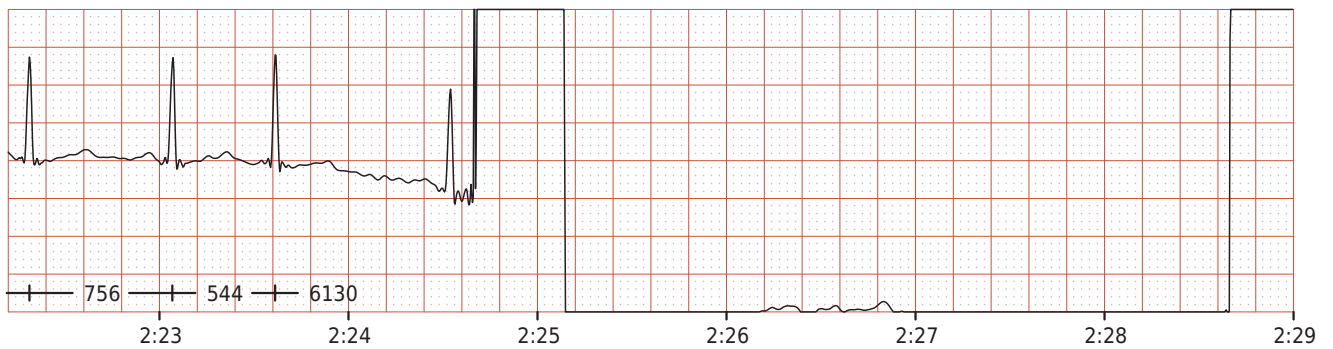

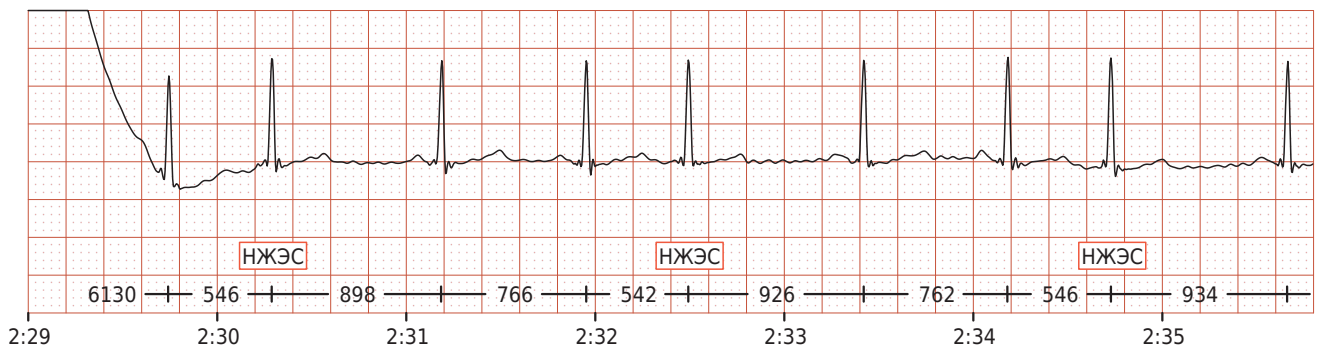

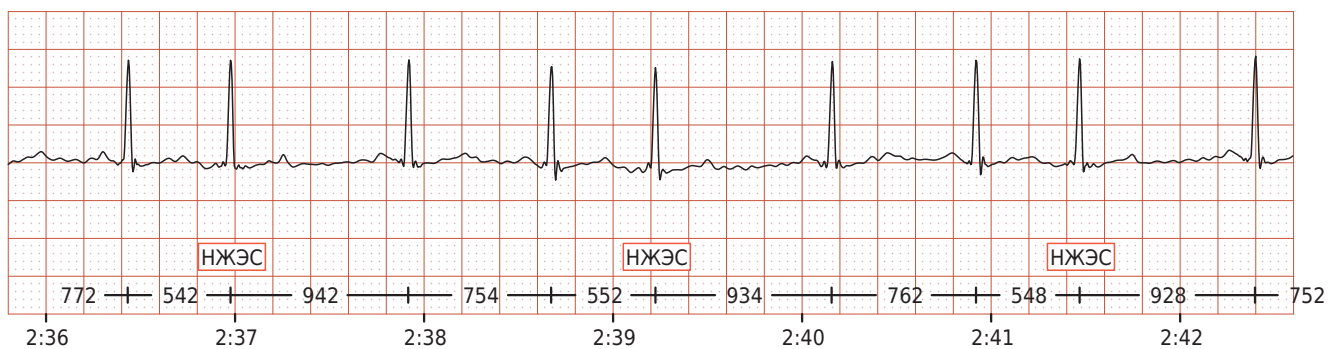

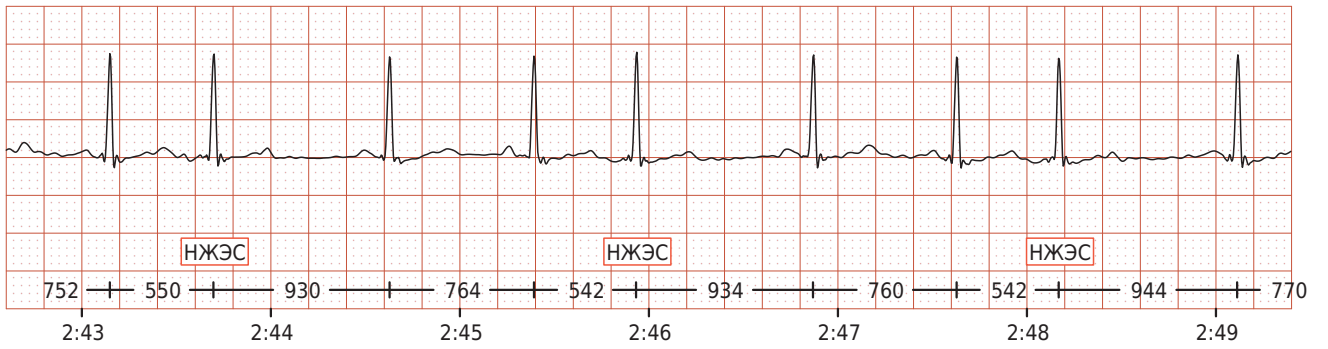

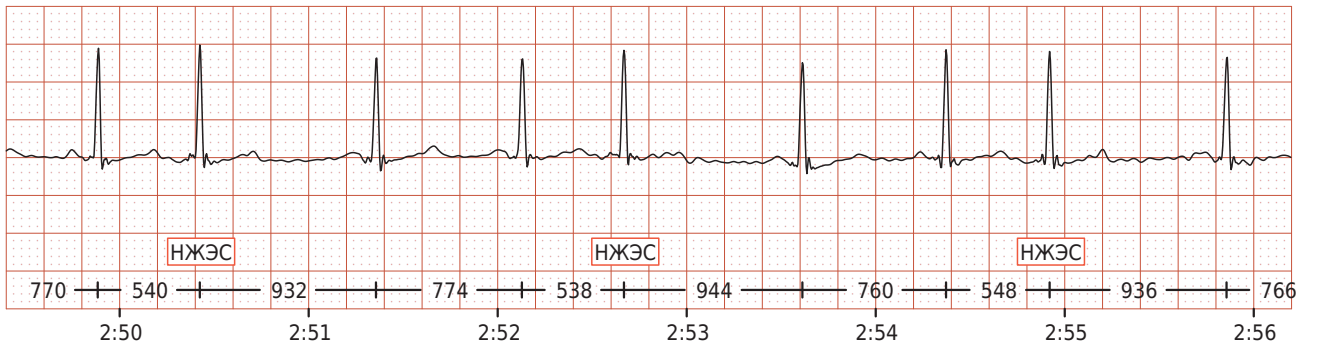

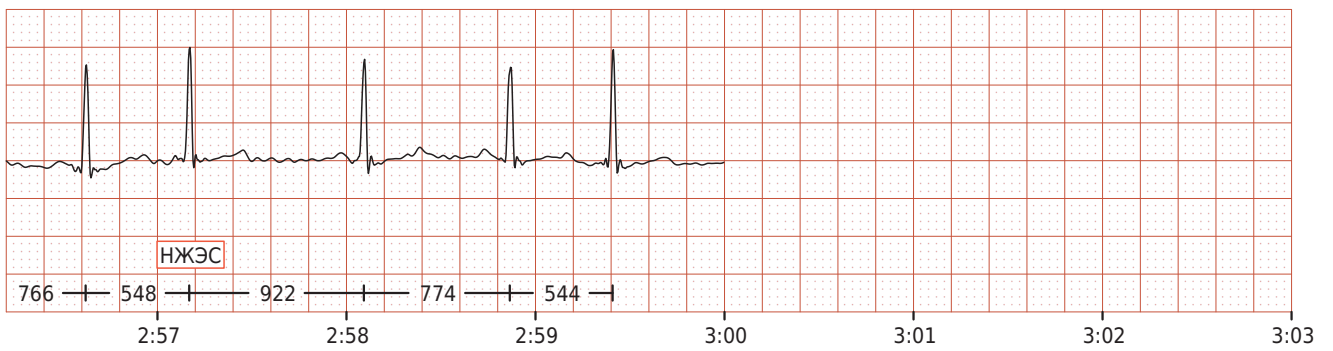

### Кардиоцикл

50 мм/с 20 мм/мВ

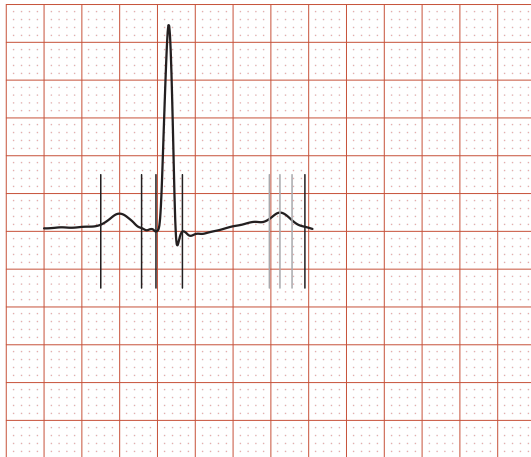

RR	=	<b>644</b>	МС
P	=	<b>108</b>	МС
PQ	=	<b>146</b>	МС
QRS	=	<b>70</b>	МС
QTc	=	<b>493</b>	МС
QT	=	<b>394</b>	МС

### Кардиоинтервалограмма

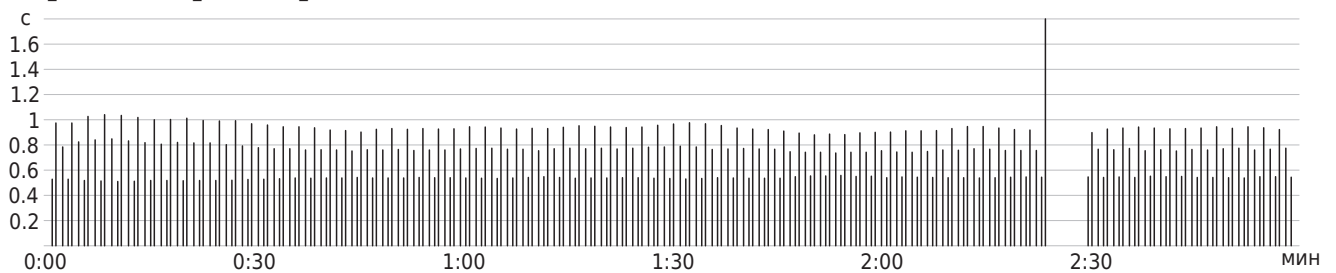

### Скаттерограмма



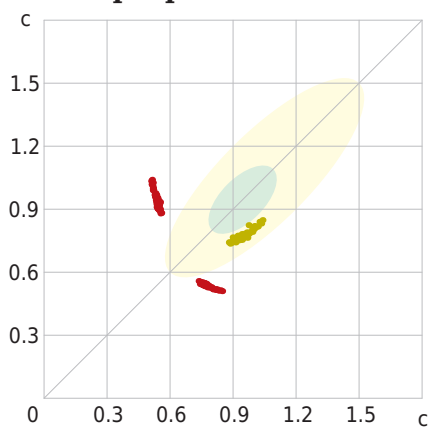

### Параметры ВСР

HR	=	<b>78</b>	/МИН
Extr	=	<b>76</b>	ШТ.



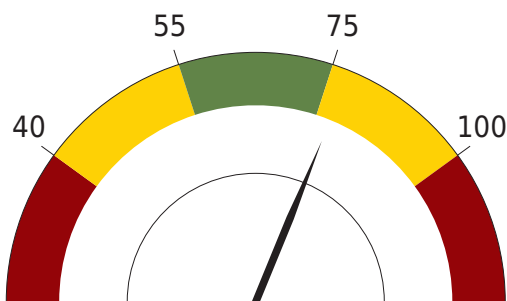

Пульс: умеренная тахикардия